



Carotid Duplex Report

Patient Name: SMITH, TIM
DOB: 18-Oct-67

Physician: SCANLAN
Exam Date: 9-Apr-21

Right	ICA	CCA
*PSV:	53	100
*EDV:	17	19
RICA STENOSIS:	< 20%	

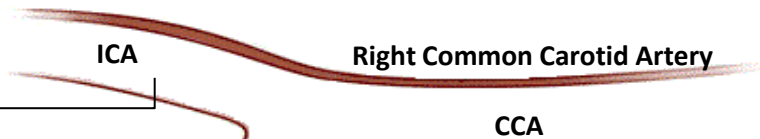

Left	ICA	CCA
*PSV:	43	78
*EDV:	17	17
LICA STENOSIS:	< 20%	

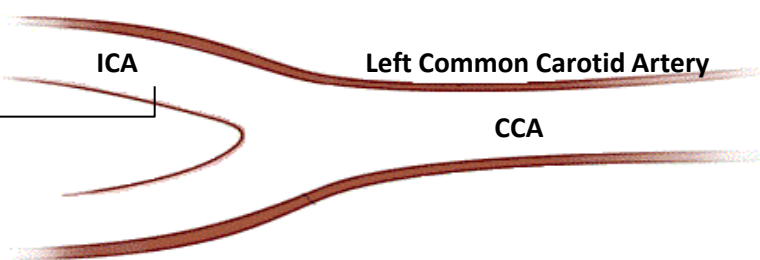

Left Vertebral Artery
Velocity: 14
Direction: Antegrade

Right Vertebral Artery
Velocity: 32
Direction: Antegrade

Vertebral Artery



COMMENT: Dynamic ultrasound scanning of the neck was performed with carotid duplex (Doppler & B-Mode ultrasound) arterial analysis including color flow and spectral analysis; Impression: Normal bilateral carotid duplex ultrasound exam.

Physicians Signature: _____



